Foot Bones MassageNerd.com



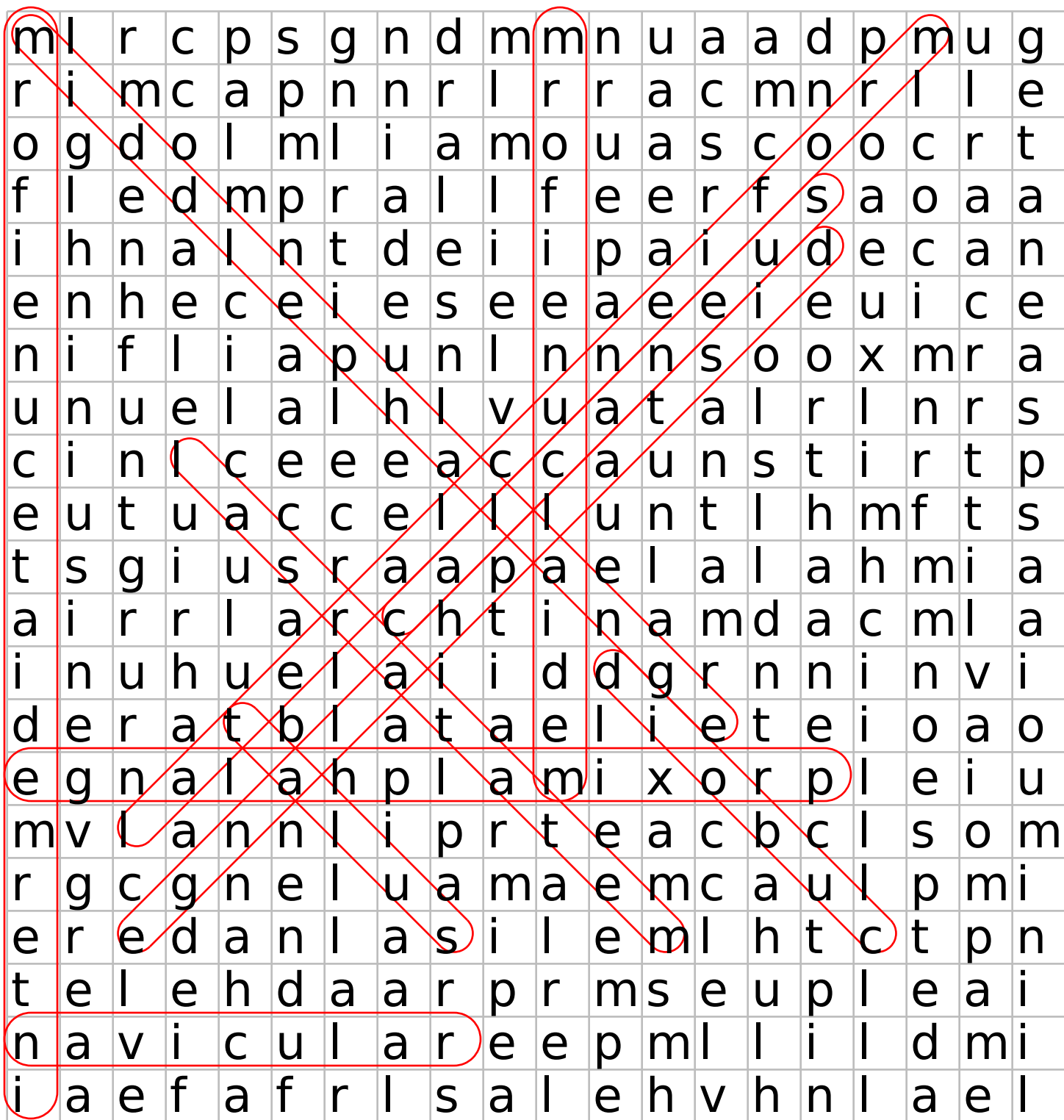

Calcaneus
Intermediate Cuneiform
Metatarsal
Proximal Phalange

Cuboid
Lateral Cuneiform
Middle Phalange
Talus

Distal Phalange
Medial Cuneiform
Navicular